

9<sup>th</sup> Edition Pediatrics Core

Neonatology:



Page 1-6, Prenatal Care > Prophylaxis for Group B *Streptococcus*

<i>Text currently reads:</i>	<i>Text should read:</i>
<ul style="list-style-type: none"> <li>GBS-colonized women undergoing C-section before onset of labor and who have intact membranes. GBS-colonized women undergoing C-section before onset of labor and who have intact membranes.</li> </ul>	<ul style="list-style-type: none"> <li>GBS-colonized women undergoing C-section before onset of labor and who have intact membranes.</li> </ul>

Page 1-19, The Newborn Examination > The Head > Craniosynostosis

<i>Text currently reads:</i>	<i>Text should read:</i>
<p>The skull grows perpendicular to the suture line; therefore, for example, premature closure of the sagittal suture prevents growth in the coronal direction, resulting in a long, thin head (scaphocephaly).</p>	<p><b>Normally</b> the skull grows perpendicular to the suture line; therefore, for example, premature closure of the sagittal suture prevents growth in the coronal direction, resulting in a long, thin head (scaphocephaly).</p>

Page 1-20, The Newborn Examination > The Head > Caput Succedaneum

<i>Text currently reads:</i>	<i>Text should read:</i>
	 <p>Figure 1-10: Caput succedaneum</p>

**Growth & Development:**

**Page 2-15, Developmental Milestones > Table 2-13**

Table currently reads:

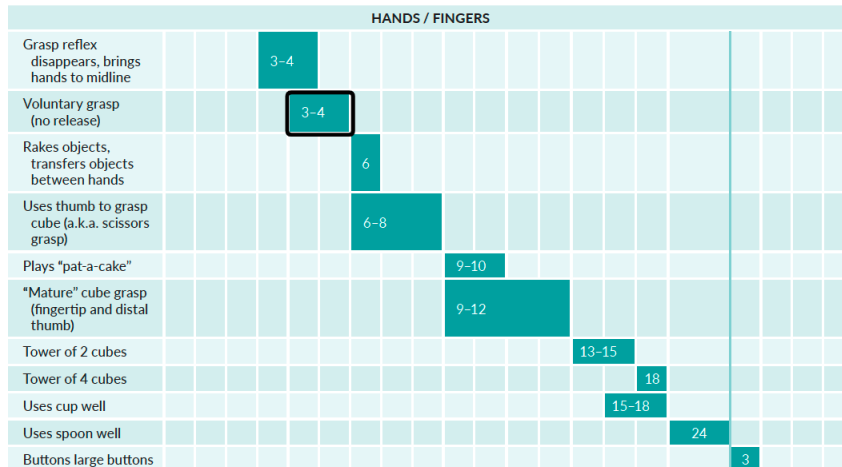

Table should read:



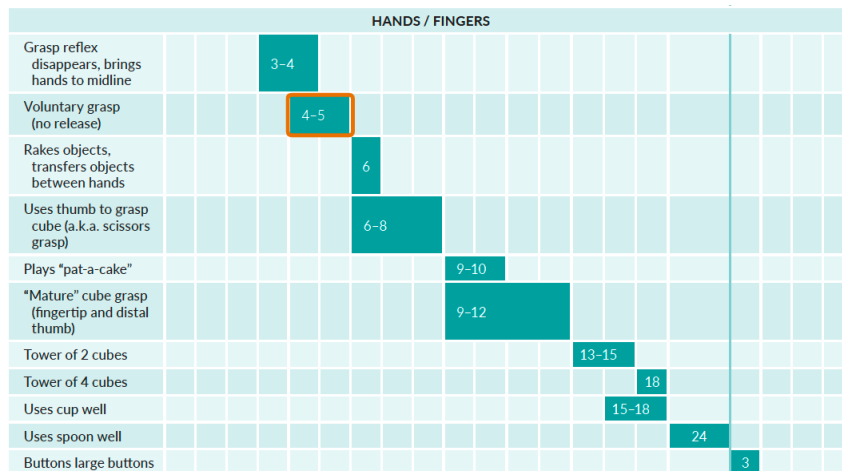

**Adolescent Medicine & Sexual Health:**

**Page 5-30, Sexually Transmitted Infections (STIs) > Infections with Vaginal Discharge > Bacterial Vaginosis**

Text currently reads:	Text should read:
About 50–75% of cases are asymptomatic. Symptomatic patients have a thin, <b>homogenous</b> , grayish-white discharge associated with a pungent “fishy” odor which is often more noticeable after intercourse or with menses.	About 50–75% of cases are asymptomatic. Symptomatic patients have a thin, <b>homogeneous</b> , grayish-white discharge associated with a pungent “fishy” odor which is often more noticeable after intercourse or with menses.

**Page 5-30, Sexually Transmitted Infections (STIs) > Infections with Vaginal Discharge > Bacterial Vaginosis**



<i>Text currently reads:</i>	<i>Text should read:</i>
Diagnosis of BV requires 3 of the 4 following (Amsel criteria): 1) <b>Homogenous</b> , grayish-white, noninflammatory discharge that smoothly coats the vaginal wall	Diagnosis of BV requires 3 of the 4 following (Amsel criteria): 1) <b>Homogeneous</b> , grayish-white, noninflammatory discharge that smoothly coats the vaginal wall

**Cardiology:**

**Page 13-23, Left-To-Right Shunts > Overview**

<i>Text currently reads:</i>	<i>Text should read:</i>
The <b>lower</b> compliance of the right ventricle allows blood to shunt left to right through the ASD.	The <b>higher</b> compliance of the right ventricle allows blood to shunt left to right through the ASD.

**Page 13-47, Pericardial Diseases > Pericarditis > Pericarditis with Effusion**

<i>Figure title reads:</i>	<i>Figure title should read:</i>
 <p><b>Image 13-42:</b> Pericardial effusion with water-bottle shape</p>	 <p><b>Figure 13-42:</b> Pericardial effusion with water-bottle shape</p>

**Nephrology & Urology:**

**Page 14-45, Chronic Kidney Disease > Malignancy-Associated AKI**

<i>Text currently reads:</i>	<i>Text should read:</i>
More on tumor lysis syndrome is found in the <b>Hematology</b> section.	More on tumor lysis syndrome is found in the <b>Oncology</b> section.

**Page 14-54, Normally Development and Urologic Abnormalities > Disorders of Voiding > Nocturnal Enuresis**

<i>Text currently reads:</i>	<i>Text should read:</i>
Nocturnal enuresis occurs in <b>10%</b> of 5-year-olds and spontaneously resolves at a rate of about 15% per year.	Nocturnal enuresis occurs in <b>approximately 15%</b> of 5-year-olds and spontaneously resolves at a rate of about 15% per year.

**Allergy & Immunology:**

**Page 16-14, Eczema > Atopic Dermatitis**

<i>Text currently reads:</i>	<i>Text should read:</i>
Up to 50% of these patients can have a false-positive result, so routine food allergy testing is not recommended.	Up to 50% of these patients can have a false-positive result, so routine food allergy testing is not recommended. <b>However, food allergy testing is recommended prior to introduction of peanut-containing foods to the 4- to 6-month-old infant who has severe eczema, egg allergy, or both.</b>

**Infectious Disease:**

**Page 17-17, Evaluation of International Adoptees > Overview**

<i>Text currently reads:</i>	<i>Text should read:</i>
More than 90% of international adoptees are from Asia (China, South Korea, Vietnam, India, Kazakhstan, and the Philippines); Latin America and the Caribbean (Guatemala, <b>Columbia</b> , and Haiti); Eastern Europe (Russia and Ukraine); and Africa (Ethiopia, Nigeria, Liberia, and Ghana). Many of these children have unknown medical histories prior to adoption and have had limited health care; evaluation can be a challenge.	More than 90% of international adoptees are from Asia (China, South Korea, Vietnam, India, Kazakhstan, and the Philippines); Latin America and the Caribbean (Guatemala, <b>Colombia</b> , and Haiti); Eastern Europe (Russia and Ukraine); and Africa (Ethiopia, Nigeria, Liberia, and Ghana). Many of these children have unknown medical histories prior to adoption and have had limited health care; evaluation can be a challenge.